



Phosphomannomutase 2 (PMM2) variants leading to hyperinsulinism-polycystic kidney disease are associated with early-onset inflammatory bowel disease and gastric antral foveolar hyperplasia

Fevronia Kiparissi¹ · Antonia Dastamani² · Liina Palm³ · Aline Azabdaftari⁴ · Luis Campos³ · Edward Gaynor¹ · Stephanie Grünwald⁵ · Holm H. Uhlig^{4,6} · Robert Kleita^{7,8} · Detlef Böckenbauer^{7,8} · Kelsey D. J. Jones^{1,9}

Received: 15 June 2022 / Accepted: 19 January 2023
© The Author(s) 2023

Abstract

Phosphomannomutase 2 (PMM2) deficiency causes Congenital Disorder of Glycosylation (PMM2-CDG), but does not have a recognised association with Inflammatory Bowel Disease (IBD). A distinct clinical syndrome of hyperinsulinism and autosomal recessive polycystic kidney disease (HIPKD) arises in the context of a specific variant in the *PMM2* promotor, either in homozygosity, or compound heterozygous with a deleterious *PMM2* variant. Here, we describe the development of IBD in three patients with PMM2-HIPKD, with onset of IBD at 0, 6, and 10 years of age. In each case, intestinal inflammation coincided with the unusual finding of gastric antral foveolar hyperplasia. IBD disease was of variable severity at onset but well controlled with conventional and first-line biologic treatment approaches. The organ-level pattern of disease manifestations in PMM2-HIPKD-IBD may reflect a loss of *cis*-acting regulatory control by hepatocyte nuclear factor 4 alpha (HNF4A). Analysis of published transcriptomic data suggests that IBD most likely arises due to an impact on epithelial cellular function. We identify a specific pattern of variation in *PMM2* as a novel association of early-onset IBD with distinctive gastric pathology.

Introduction

Genetic variation contributes substantially to the multifactorial aetiopathogenesis of Inflammatory Bowel Disease (IBD) (Graham and Xavier 2020). While this contribution is generally polygenic, in some patients, IBD-like inflammation arises consequent to a highly penetrant monogenic disorder (Ouahed et al. 2020). Identification of monogenic drivers of IBD can facilitate the implementation of specific

personalised treatment strategies, and has contributed to our understanding of the biology of induction and resolution of inflammation in the gastrointestinal tract (Uhlig and Powrie 2018).

Phosphomannomutase 2, encoded by the *PMM2* gene, is a cytosolic enzyme catalysing one of the first steps of the N-glycosylation pathway, which is responsible for the post-translational modification of a diverse array of proteins and lipids. Biallelic deleterious variants in *PMM2* underlie the

✉ Kelsey D. J. Jones
kelsey.jones@gosh.nhs.uk

¹ Department of Paediatric Gastroenterology & Nutrition, Great Ormond Street Hospital for Children NHS Foundation Trust, London, UK

² Department of Paediatric Endocrinology, Great Ormond Street Hospital for Children NHS Foundation Trust, London, UK

³ Department of Histopathology, Great Ormond Street Hospital for Children NHS Foundation Trust, London, UK

⁴ Translational Gastroenterology Unit, Nuffield Department of Clinical Medicine, University of Oxford, Oxford, UK

⁵ Department of Metabolic Medicine, Great Ormond Street Hospital for Children NHS Foundation Trust, London, UK

⁶ Department of Paediatrics and Biomedical Research Centre, University of Oxford, Oxford, UK

⁷ Department of Renal Medicine, University College London, London, UK

⁸ Department of Paediatric Nephrology, Great Ormond Street Hospital for Children NHS Foundation Trust, London, UK

⁹ The Kennedy Institute of Rheumatology, Nuffield Department of Orthopaedics, Rheumatology, and Musculoskeletal Sciences, University of Oxford, Oxford, UK

commonest Congenital Disorder of Glycosylation (CDG) disease (PMM2-CDG). PMM2-CDG is a complex multi-system disorder. Although diarrhoea is relatively common, sometimes associated with minor, focal enteropathy (Schiff et al. 2017; Altassan et al. 2019), there is no recognised association with IBD-like intestinal inflammation (Schiff et al. 2017; Francisco et al. 2020). We recently reported a cohort of patients affected by hyperinsulinaemic hypoglycaemia (HI) and autosomal recessive polycystic kidney disease (HIPKD) and identified a specific underlying variant in the promotor of *PMM2*, which was found either in homozygosity or in *trans* with deleterious variants in *PMM2* (Cabezas et al. 2017). Here, we report that three of these patients have additionally developed Inflammatory Bowel Disease (IBD) in childhood, and manifest a distinctive pattern of gastric antral disease involvement.

Case series

Patient 1 (P1, male, European) presented at 6 months of age with bloody diarrhoea and eczema, unresponsive to dietary dairy restriction. At endoscopy, there were macroscopic features of inflammation in the oesophagus, stomach, duodenum, and throughout the colon. The presence of ‘gastric polyps’ was noted, but polypectomy was not attempted due to the age of the patient, and a pictorial record was not preserved. Histopathologically, there were minor inflammatory changes in the oesophagus and stomach, and chronic inflammation with villous blunting and crypt hyperplasia in the duodenum (Supplementary Fig. 1a). In the colon, there was moderate chronic active pancolitis with architectural distortion, cryptitis, crypt abscess formation, and Paneth cell metaplasia (Supplementary Fig. 1b, c). There were no granulomata. A course of oral corticosteroids was associated with remission and P1 was maintained on azathioprine and sulfasalazine. At 13 months of age, symptomatic hypoglycaemic episodes were identified in the context of fasting. Hyperinsulinism (HI) was confirmed, and he commenced treatment with diazoxide and chlorothiazide. At 17 months of age, persistent asymptomatic hypertension led to the identification of polycystic kidney disease (PKD), and treatment with enalapril, spironolactone, and furosemide was initiated. Gastrointestinal symptoms abated over the following years and azathioprine, then sulfasalazine, were stopped. However, despite there being no upper gastrointestinal symptoms, on follow-up endoscopies gastric antral abnormalities continued to be evident, with the development of foveolar hyperplasia and even a hyperplastic polypoid appearance, which has persisted (Fig. 1a, b, c). *Helicobacter* infection was never identified, and the appearances were unresponsive to treatment with lansoprazole, to a trial of swallowed viscous budesonide, or a repeated course of azathioprine. The patient is

presently 6 years of age, symptom free, thriving, with no neurological or developmental concerns, stable on treatment with respect to his hyperinsulinism and hypertension, and receives no immunomodulatory IBD-directed drugs.

Patient 2 (P2, male, European) had an antenatal diagnosis of PKD based on ultrasound findings. He developed symptomatic hyperinsulinaemic hypoglycaemia in the first few days of life. He was managed with diazoxide, chlorothiazide, amlodipine, and propranolol. He received a living-related renal transplant at 2 years of age as a result of deteriorating renal function and hypertension. As part of the pre-transplant workup, although asymptomatic, he underwent oesophago-gastro-duodenoscopy (OGD) specifically to rule out the presence of varices in view of the general risk of portal hypertension in PKD, and ‘gastropathy’ was noted. At 10 years of age, he developed bloody-mucoid diarrhoea. At endoscopy, patchy gastric antral redness was noted, corresponding with foveolar hyperplasia (Fig. 1d) and active inflammation with neutrophils invading the glandular epithelium (Fig. 1e). There was moderately severe patchy inflammatory activity through the colon macroscopically, corresponding with histopathologic findings of chronic active pancolitis with cryptitis and some epithelial apoptosis, but no crypt abscesses or granulomata (Supplementary Fig. 1d). Small intestine was normal endoscopically and on MRI. P2 was commenced on azathioprine and infliximab at diagnosis in order to secure prompt disease control since a gradual decline in renal allograft function meant that a further transplant was planned. He achieved stable remission within a few weeks. Hyperinsulinism is well controlled on treatment, he is thriving, with no neurological, developmental or other concerns.

Patient 3 (P3, male, European) had HI and PKD diagnosed in the first few days of life, having developed symptomatic hypoglycaemia and hypertension. He was managed with diazoxide, chlorothiazide, and propranolol—subsequently switched to enalapril. He had eczema that was difficult to manage, and Type 1 hypersensitivity (anaphylaxis) to egg. At 6 years of age, he developed watery and mucoid diarrhoea. Endoscopy revealed eosinophilic oesophagitis (mucosal oedema, longitudinal furrows, and an eosinophilic infiltrate of 46 eosinophils per $\times 40$ high power field with eosinophilic microabscesses). Discrete red patches were noted in the gastric antrum, corresponding to a degree of foveolar hyperplasia with non-specific chronic active gastritis (Fig. 1f). The small intestine was macroscopically normal. In the colon, there were multiple discrete shallow ulcers with intervening areas of normal tissue, predominantly in the left colon. Histopathology confirmed patchy active inflammation with cryptitis and crypt abscesses. There were no granulomata, and no eosinophilic infiltration. He has been initiated on treatment with systemic corticosteroids and azathioprine. Hyperinsulinism and hypertension are well

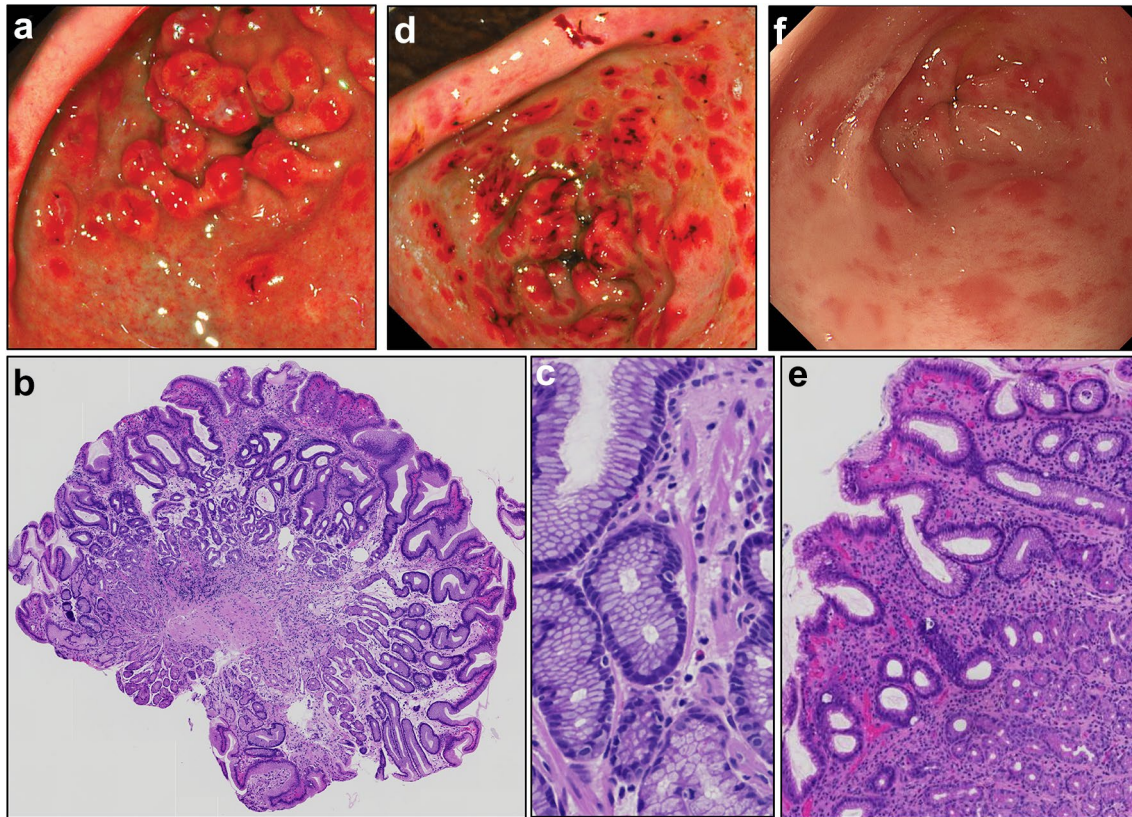

Fig. 1 **a** Endoscopic view of the gastric antrum for P1 demonstrating a polypoid appearance at the pylorus with minor visible surface erosion. **b, c** Representative gastric antral polypoid pathology from P1 demonstrating a polypoid mucosal appearance with elongated and tortuous, corkscrew-like foveolae, and **c** smooth muscle wisps extending to the surface. **d** Endoscopic view of the gastric antrum for P2 demonstrating mucosal surface irregularity, patchy redness, and the

suggestion of a minor degree of polypoid change at the pylorus with more significant surface erosions and sub-mucosal haemorrhage. **e** Representative gastric antral pathology from P2 demonstrating focal elongation, branching, and dilatation of the gastric pits with additional moderately chronic active inflammatory changes. **f** Endoscopic view of the gastric antrum for P3 demonstrating patchy redness

controlled on treatment, he is thriving with no neurological or developmental concerns.

The patients were members of a cohort with HI and PKD, who have been previously reported (Cabezas et al. 2017). They all carry the promoter variant in *PMM2* (c.-167G>T) *in trans* with a pathogenic variant (c.422G>A; p.Arg141His).

Protein expression of *PMM2* and *HNF4A* (see discussion, below) was assessed by immunohistochemistry in P1 and P2 (Supplementary Fig. 2). *PMM2* staining was most prominent in the epithelium. There appeared to be reduced protein expression for P1 compared to control, especially in the gastric antrum and colon, but for P2 the expression profile closely matched the control sample.

None of the patients had recurrent or atypical infections suggesting a primary immunodeficiency, and immunologic workups (including lymphocyte subsets, IgA, IgG, IgM, IgE, Tetanus & Pneumococcal vaccine responses, neutrophil oxidative burst, functional evaluation of SAP/XIAP) were unremarkable for P1 and P2. P3 has elevated total IgE (350

KU/L) and specific IgEs to multiple food and environmental allergens. P1 and P2 have had targeted genetic analysis of a panel of monogenic IBD-associated genes, with no pathogenic variants identified. Transferrin isoelectric focusing was normal in all the patients.

Discussion

The observation of intestinal inflammation and gastric antral foveolar hyperplasia in three patients with identical pathogenic genetic variants in the *PMM2* locus, from independent kindreds, extends the previously reported spectrum of *PMM2*-related HI/ARPKD disease. It identifies *PMM2* as a potential novel Mendelian association of early-onset IBD (age of onset 0, 6, and 10 years). We currently estimate a low penetrance of IBD of 10% (95% confidence intervals 3.5–25.6%) based on 30 patients in the literature (Cabezas et al. 2017; Moreno Macian et al. 2020; Prasher et al. 2020; Dorval et al. 2021), and 3 patients with IBD (described

here—there have been no prior reports of IBD in this patient group).

The distinctive gastric manifestations, particularly prominent in P1 and P2, have not been previously described in the context of early-onset/monogenic IBD to our knowledge. Hyperplastic polyps are a common type of gastric polyp identified in adults, arising secondary to non-specific but significant gastric inflammation, especially due to *Helicobacter pylori*. They are extremely rare in children. The patients reported here never had *H. pylori* identified, never had prominent upper GI symptoms, and histopathologic inflammation in the stomach was always fairly mild (Kovari et al. 2021; Ouyang et al. 2021). Macroscopic and histopathologic findings were not in keeping with any of the juvenile polyposis syndromes or Menetrier's disease. We consider that the presence of such an unusual gastric pathology (for their age) in a group of patients with the same genetic background lends credence to the concept of a genuine association between PMM2-HIPKD and gastrointestinal pathology as opposed to coincidence. In terms of management, malignant transformation of hyperplastic polyps is rare, but surveillance is recommended (Banks et al. 2019). For P1, at least, the appearances have remained stable over time, and it is notable that both P1 and P2 had macroscopic gastric pathology documented very early in life, and have, therefore, possibly been living with foveolar hyperplasia for many years. In the absence of symptoms or concerns for dysplasia, we have never attempted polypectomy.

The proposed association between PMM2-HIPKD and intestinal inflammation is puzzling in view of the fact that comparatively large, longitudinal cohort studies have failed to identify any equivalent association with PMM2-CDG (Schiff et al. 2017; Altassan et al. 2019). However, this is also the case with the other key manifestations of hyperinsulinism and cystic kidney disease, both of which are ubiquitous in currently described PMM2-HIPKD cases but rare in PMM2-CDG (1%, and 2% of cases, respectively) (Altassan et al. 2018; Moravej et al. 2020). We have hypothesised that the distinctive pattern of organ involvement in HIPKD may be a consequence of the promotor variant interrupting an interaction with tissue-specific *cis*-acting regulatory elements (Fig. 2a). We have experimentally demonstrated that the c.-167G > T variant impacts ZNF143 binding, and suggested this may lead to destabilisation of a chromatin loop which, in the wild type, may bring the promotor into physical proximity with regulatory elements. The presence of multiple potential binding sites for HNF4A in the loop, along with the fact that HNF4A tissue-specific expression mirrors the pathology in HIPKD, led us to speculate that this transcription factor may underlie the organ specificity (Cabezas et al. 2017). The extension of HIPKD's spectrum of disease to include the GI tract is consistent with this hypothesis since

HNF4A expression seems to reflect all the organ pathology seen in PMM2-related disease, i.e. kidney (polycystic kidney disease), pancreatic (hyperinsulinaemic hypoglycaemia), liver (hepatic cysts), gastric (foveolar hyperplasia), and intestinal tissue (inflammatory bowel disease) (Fig. 2b) (Uhlen et al. 2015). However, even in HNF4A-expressing cells, the mechanism by which this transcription factor interaction impacts on PMM2 expression/function such that patients with PMM2-HIPKD experience a materially greater impact than those with PMM2-CDG is unclear. It is notable that in all three patients, the c.-167G > T promotor variant is *in trans* with the c.422G > A p.Arg141His variant, which has been shown to have the most substantial impact on PMM2 enzymatic activity—effectively null—and is never found in homozygosity (presumed embryologically lethal) (Yuste-Checa et al. 2015; Matthijs et al. 1998). It is plausible that in cells where HNF4A is important for the regulation of *PMM2* transcription, the PMM2-HIPKD combination of 'blocked' transcription of a normal variant (c.-167G > T) plus 'null' (p.Arg141His) might be associated with more-reduced cell type-specific transcription than that occurring in PMM2-CDG where there is typically 'null' (e.g. p.Arg141His) alongside a complementary allele that has less-severely reduced enzymatic activity and retains the capacity for HNF4A transcriptional control. Against this, our previous *in vitro* work with renal and pancreatic cell lines, and nephrectomy tissue from an affected patient, identified only a partial reduction in transcription with the promotor variant, and does not conclusively support a hypothesis that PMM2 enzyme activity is lower in HNF4A-expressing cells of PMM2-HIPKD patients versus those with PMM2-CDG—especially those harbouring more damaging combinations of variants. We can speculate that our prior *in vitro* work may not have captured the full range of cell type-specific effects of the promotor variant, and certain cell types in the gastrointestinal tract might be particularly severely affected. This is a testable hypothesis and should be addressed experimentally. Furthermore, HNF4A expression levels are dynamic and context specific, with a circadian periodicity (Qu et al. 2018), and impacted by diverse dietary and microbial cues (Lickwar et al. 2022). We speculate that this might engender a dynamic regulation of N-glycosylation that is somehow important for mucosal immune homeostasis.

We have considered whether the association between HIPKD and intestinal inflammation might be explained by some other common confounding exposure, for example medications for renal disease/hyperinsulinism, but have not identified any other likely candidates. Although P2 was immunosuppressed at point of development of IBD following his renal transplant, the *de novo* development of IBD

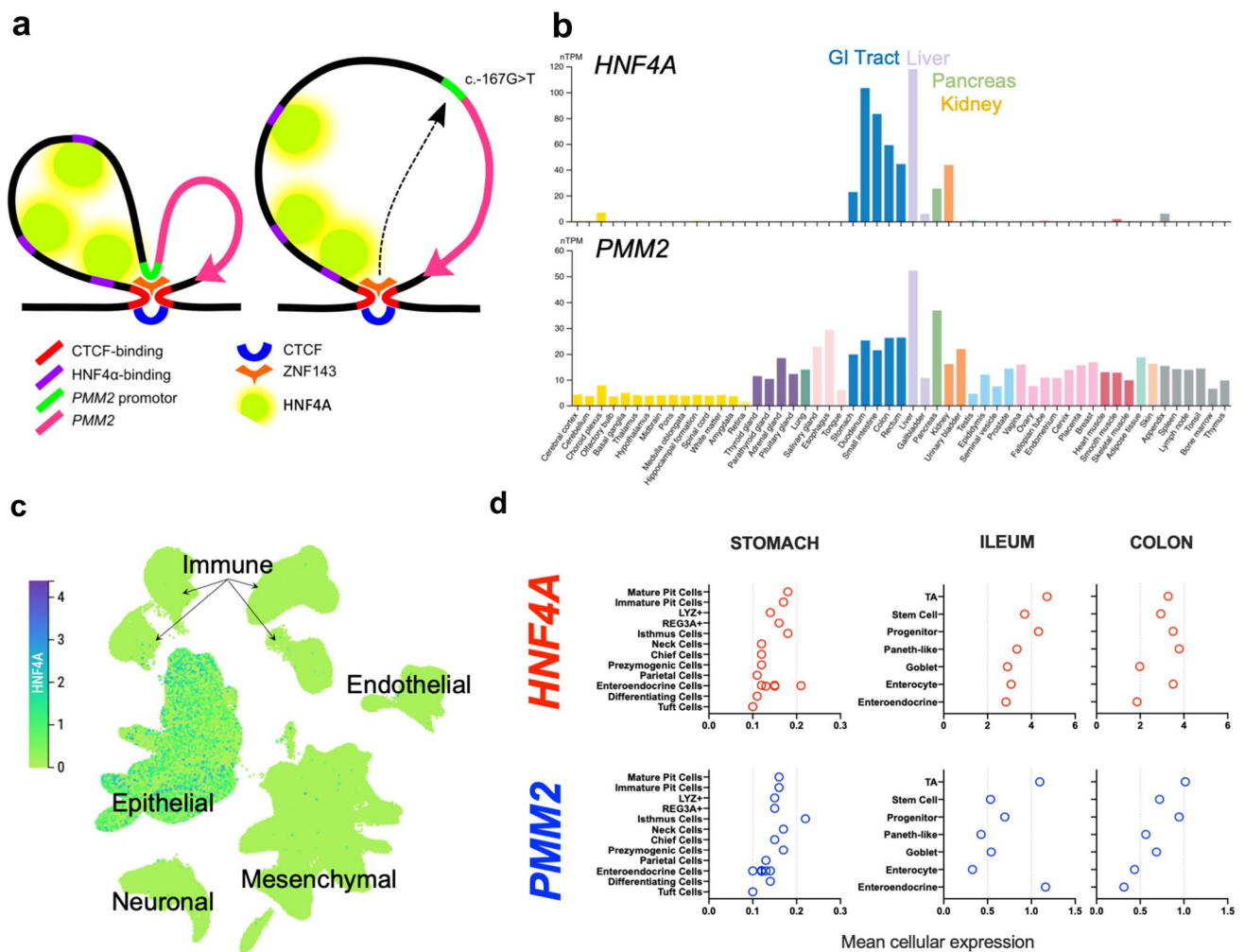

Fig. 2 **a** Simplified cartoon illustrating proposed mechanism of organ/tissue specificity. ZNF143 binds the WT promoter (left) and CTCF-binding sites, altering the 3-dimensional structure of the CTFE delimited chromatin loop and bringing the PMM2 promoter into proximity with HNF4A binding sites. In cells where HNF4A is expressed, it is thereby able to interact with the PMM2 promoter and function as a cis-acting regulatory element. The c.-167G>T mutant promoter (right) has reduced affinity for ZNF143, disrupting the approximation of promoter and HNF4A binding sites and reducing the HNF4A-dependent transcriptional regulation (adapted from Rubio Cabezas et al. 2017). **b** Comparison of tissue level expression of *HNF4A* (upper bar chart), and *PMM2* (lower), (images available from The Human Protein Atlas v21.1 <https://www.proteinatlas.org/ENSG00000140650-PMM2/tissue>, <https://www.proteinatlas.org/ENSG00000101076-HNF4A/tissue>) (Uhlen et al. 2015): *PMM2* is broadly expressed across tissues, whereas the tissue-specific expression of *HNF4A* closely matches the disease manifestations of patients with *PMM2*-HIPKD. **c** Single cell transcriptomic data from the Gut Cell Survey (www.gutcellatlas.org) (Elmentaite et al. 2021) illustrates that intestinal *HNF4A* expression is restricted to the epithelium (image from <https://www.gutcellatlas.org/spacetime/full/>). **d** Single cell transcriptomic data from human gastric epithelium (Busslinger et al. 2021) identifies isthmus cells as having the highest conjoint *HNF4A*/*PMM2* expression. In ileum and colon, *HNF4A* and *PMM2* are broadly expressed across cell types (Wang et al. 2020). Similar to the stomach, expression by stem- and progenitor cells is prominent

in renal transplant recipients is extremely rare (Gioco et al. 2020).

The immunohistochemical staining undertaken reveals a normal distribution of HNF4A protein expression in the patients, with the expected restriction to the epithelial compartment. *PMM2* is more widely expressed, but also most prominent in the epithelium. One tested patient had low *PMM2* protein expression levels, whereas the other had levels comparable to control tissue. Unfortunately,

we do not expect the available anti-*PMM2* antibodies to distinguish between protein derived from non-mutated *PMM2* versus *PMM2* with a missense disease-causing variant (e.g. p.Arg141His). Therefore, although the protein is present, we expect the enzymatic activity to be low as it will predominantly reflect the p.Arg141His allele. There is some evidence that mutant protein is less stable than WT and this could contribute to the reduced levels seen in P1, but their discrepancy with P2 is not explained and we

hesitate to draw any firm conclusions from such a small sample size (Yuste-Checa et al. 2015). To date, we have been unable to access biopsy tissue for further study (e.g. transcriptomic analysis, tissue-specific glycosylation), but suggest this could be a productive area for future clinical and experimental research.

The epithelial restriction of HNF4A we have demonstrated in the GI tract is in keeping with published data that indicate it is expressed across diverse intestinal epithelial cell subtypes (Fig. 2c, d) (Elmentaite et al. 2021; Wang et al. 2020). The N-glycosylation pathway, in which PMM2 has an essential role, is particularly important in facilitating release of proteins from the endoplasmic reticulum for extracellular secretion (Medus et al. 2017), and several specialised intestinal epithelial cells have functional roles that depend on protein secretion. Blocking N-glycosylation results in reduced MUC2 secretion and increased ER (endoplasmic reticulum) stress in goblet cells (Asker et al. 1998; Tawiah et al. 2018). Goblet cell ER stress has been implicated in the development of intestinal inflammation both in animal models and a recently described monogenic association of IBD involving *AGR2* (Al-Shaibi et al. 2021; Adolph et al. 2013). However, there is no goblet cell depletion evident in our patients, and goblet cell expression of *HNF4A* is notably low compared to other epithelial cells (Fig. 2d). In the stomach, reanalysis of existing single cell data identifies proliferative isthmus cells as the major cell type with the highest conjoint expression of *HNF4A* and *PMM2* (Fig. 2d) (Busslinger et al. 2021). In mice, targeted deletion of *Hnf4a* in the stomach is associated with enhanced isthmus cell proliferation and increased gastric unit length (Moore et al. 2016), and directed expression of the *Kras* oncogene in this lineage resulted in foveolar hyperplasia (Kinoshita et al. 2019). We, therefore, propose that the development of gastric antral foveolar hyperplasia in HIPKD reflects an epithelial-intrinsic dysregulation of isthmus cell proliferation.

Monogenic IBD can cause a severe and treatment resistant disease course, but PMM2-related IBD appears to be relatively mild form of IBD (best classified as IBD-unclassified (IBDU)) and responds to standard treatments (azathioprine, sulfasalazine, infliximab). None of these patients were considered for therapy escalation such as haematopoietic stem cell transplantation, and the gene expression data and the current model of pathogenicity suggest that would not be curative.

In summary, PMM2-HIPKD, arising consequent to variants in PMM2, is associated with early-onset inflammatory bowel disease and distinctive gastric pathology. With relatively low penetrance, a small number of patients, and no definitive explanatory mechanism we leave open the possibility of a chance association. Based on gene expression data, we propose that PMM2-HIPKD-IBD is taxonomically

best categorised as an epithelial-intrinsic defect pending further functional characterisation (Bolton et al. 2022).

Supplementary Information The online version contains supplementary material available at <https://doi.org/10.1007/s00439-023-02523-7>.

Acknowledgements We are grateful to the patients and their families for providing consent for publication, and for their input to the manuscript. We are grateful to Jason Mills for helpful discussions. We are grateful to Nick Ilott for help with single cell data preparation. We are grateful to Jutta Kogelmeier and the Paediatric IBD Team at Great Ormond Street Hospital for clinical support.

Author contributions All authors contributed to the clinical and pathophysiological analysis. Preparation of figures and analysis of published transcriptomic data was by KDJJ and AA. LC did the immunohistochemistry. KDJJ wrote the first draft of the manuscript, all authors contributed to revisions, read, and approved the final manuscript.

Funding KDJJ is supported by research funding from the UK Medical Research Council (MRC) (MR/R008019/1). HHU acknowledges research support from The Leona M and Harry B Helmsley Charitable Trust, the National Institute of Health and Care Research (NIHR) Biomedical Research Centre Oxford, and from the Central and South NHS Genomic Medicine Service Alliance Transformational Project. AA is supported by the Deutsche Forschungsgemeinschaft (DFG; German Research Foundation, project number 501883972).

Data availability The datasets generated during the current study are available from the corresponding author on reasonable request.

Declarations

Conflicts of interest The authors have no relevant financial or non-financial interests to declare.

Ethical approval No ethical approval was sought for this case series report.

Consent to participate, and publish Written informed consent to participation was obtained from each of the three sets of parents. Informed consent was provided for publication of all the images in the report.

Open Access This article is licensed under a Creative Commons Attribution 4.0 International License, which permits use, sharing, adaptation, distribution and reproduction in any medium or format, as long as you give appropriate credit to the original author(s) and the source, provide a link to the Creative Commons licence, and indicate if changes were made. The images or other third party material in this article are included in the article's Creative Commons licence, unless indicated otherwise in a credit line to the material. If material is not included in the article's Creative Commons licence and your intended use is not permitted by statutory regulation or exceeds the permitted use, you will need to obtain permission directly from the copyright holder. To view a copy of this licence, visit <http://creativecommons.org/licenses/by/4.0/>.

References

- Adolph TE, Tomczak MF, Niederreiter L, Ko HJ, Bock J, Martinez-Naves E, Glickman JN, Tschurtschenthaler M, Hartwig J, Hosomi S, Flak MB, Cusick JL, Kohno K, Iwawaki T, Billmann-Born S, Raine T, Bharti R, Lucius R, Kweon MN, Marciniak SJ, Choi A, Hagen SJ, Schreiber S, Rosenstiel P, Kaser A, Blumberg RS

- (2013) Paneth cells as a site of origin for intestinal inflammation. *Nature* 503:272–276
- Al-Shaibi AA, Abdel-Motal UM, Hubrack SZ, Bullock AN, Al-Marri AA, Agrebi N, Al-Subaiey AA, Ibrahim NA et al (2021) Human *Agr2* deficiency causes mucus barrier dysfunction and infantile inflammatory bowel disease. *Cell Mol Gastroenterol Hepatol* 12(5):1809–1830
- Altassan R, Witters P, Saifudeen Z, Quelhas D, Jaeken J, Levtchenko E, Cassiman D, Morava E (2018) renal involvement in *pmm2*-Cdg, a mini-review. *Mol Genet Metab* 123:292–296
- Altassan R, Peanne R, Jaeken J, Barone R, Bidet M, Borgel D, Brasil S, Cassiman D, Cechova A, Coman D, Corral J, Correia J, De La Morena-Barrío ME, De Lonlay P, Dos Reis V, Ferreira CR, Fiumara A, Francisco R, Freeze H, Funke S, Gardeitchik T, Gert M, Girad M, Giros M, Grunewald S, Hernandez-Caselles T, Honzik T, Hutter M, Krasnewich D, Lam C, Lee J, Lefeber D, Marques-De-Silva D, Martinez AF, Moravej H, Ounap K, Pascoal C, Pascreau T, Patterson M, Quelhas D, Raymond K, Sarkhail P, Schiff M, Seroczynska M, Serrano M, Seta N, Sykut-Cegielska J, Thiel C, Tort F, Vals MA, Videira P, Witters P, Zeevaert R, Morava E (2019) International clinical guidelines for the management of phosphomannomutase 2-congenital disorders of glycosylation: diagnosis, treatment and follow up. *J Inher Metab Dis* 42:5–28
- Asker N, Axelsson MA, Olofsson SO, Hansson GC (1998) Dimerization Of the human *Muc2* mucin in the endoplasmic reticulum is followed by a n-glycosylation-dependent transfer of the mono- and dimers to the golgi apparatus. *J Biol Chem* 273:18857–18863
- Banks M, Graham D, Jansen M, Gotoda T, Coda S, Di Pietro M, Uedo N, Bhandari P, Pritchard DM, Kuipers EJ, Rodriguez-Justo M, Novelli MR, Ragunath K, Shepherd N, Dinis-Ribeiro M (2019) British society of gastroenterology guidelines on the diagnosis and management of patients at risk of gastric adenocarcinoma. *Gut* 68:1545–1575
- Bolton C, Smillie CS, Pandey S, Elmentaite R, Wei G, Argmann C, Aschenbrenner D, James KR, MCGovern DPB, Macchi M, Cho J, Shouval DS, Kammermeier J, Koletzko S, Bagalopal K, Capitani M, Cavouridis A, Pires E, Weidinger C, McCullagh J, Arkwright PD, Haller W, Siegmund B, Peters L, Jostins L, Travis SPL, Anderson CA, Snapper S, Klein C, Schadt E, Zilbauer M, Xavier R, Teichmann S, Muise AM, Regev A, Uhlig HH (2022) An integrated taxonomy for monogenic inflammatory bowel disease. *Gastroenterology* 162:859–876
- Busslinger GA, Weusten BLA, Bogte A, Begthel H, Brosens LAA, Clevers H (2021) Human gastrointestinal epithelia of the esophagus, stomach, and duodenum resolved at single-cell resolution. *Cell Rep* 34:108819
- Cabezas OR, Flanagan SE, Stanescu H, Garcia-Martinez E, Caswell R, Lango-Allen H, Anton-Gamero M, Argente J, Bussell AM, Brandli A, Cheshire C, Crowne E, Dumitriu S, Drynda R, Hamilton-Shield JP, Hayes W, Hofherr A, Iancu D, Issler N, Jefferies C, Jones P, Johnson M, Kesselheim A, Klootwijk E, Koettgen M, Lewis W, Martos JM, Mozere M, Norman J, Patel V, Parrish A, Perez-Cerda C, Pozo J, Rahman SA, Sebire N, Tekman M, Turnpenny PD, Hoff WV, Viering D, Weedon MN, Wilson P, Guay-Woodford L, Kleta R, Hussain K, Ellard S, Bockenhauer D (2017) Polycystic kidney disease with hyperinsulinemic hypoglycemia caused by a promoter mutation in phosphomannomutase 2. *J Am Soc Nephrol* 28:2529–2539
- Dorval G, Jeanpierre C, Moriniere V, Tournant C, Bessieres B, Attie-Bittach T, Amiel J, Spaggari E, Ville Y, Merieau E, Gubler MC, Saunier S, Heidet L (2021) Cystic kidney diseases associated with mutations in phosphomannomutase 2 promoter: a large spectrum of phenotypes. *Pediatr Nephrol* 36:2361–2369
- Elmentaite R, Kumasaka N, Roberts K, Fleming A, Dann E, King HW, Kleshchevnikov V, Dabrowska M, Pritchard S, Bolt L, Vieira SF, Mamanova L, Huang N, Perrone F, Goh Kai'en I, Lisgo SN, Katan M, Leonard S, Oliver TRW, Hook CE, Nayak K, Campos LS, Dominguez Conde C, Stephenson E, Engelbert J, Botting RA, Polanski K, Van Dongen S, Patel M, Morgan MD, Marioni JC, Bayraktar OA, Meyer KB, He X, Barker RA, Uhlig HH, Mahbubani KT, Saeb-Parsy K, Zilbauer M, Clatworthy MR, Haniffa M, James KR, Teichmann SA (2021) Cells of the human intestinal tract mapped across space and time. *Nature* 597:250–255
- Francisco R, Pascoal C, Marques-Da-Silva D, Brasil S, Pimentel-Santos FM, Altassan R, Jaeken J, Grosso AR, Dos Reis Ferreira V, Videira PA (2020) New insights into immunological involvement in congenital disorders of glycosylation (Cdg) from a people-centric approach. *J Clin Med* 9(7):2092
- Gioco R, Corona D, Ekser B, Puzzo L, Inserra G, Pinto F, Schipa C, Privitera F, Veroux P, Veroux M (2020) Gastrointestinal complications after kidney transplantation. *World J Gastroenterol* 26:5797–5811
- Graham DB, Xavier RJ (2020) Pathway paradigms revealed from the genetics of inflammatory bowel disease. *Nature* 578:527–539
- Kinoshita H, Hayakawa Y, Konishi M, Hata M, Tsuboi M, Hayata Y, Hikiba Y, Ihara S, Nakagawa H, Ikenoue T, Ushiku T, Fukayama M, Hirata Y, Koike K (2019) Three types of metaplasia model through *kras* activation, *pten* deletion, or *Cdh1* deletion in the gastric epithelium. *J Pathol* 247:35–47
- Kovari B, Kim BH, Lauwers GY (2021) The pathology of gastric and duodenal polyps: current concepts. *Histopathology* 78:106–124
- Lickwar CR, Davison JM, Kelly J, Mercado GP, Wen J, Davis BR, Tillman MC, Semova I, Andres SF, Vale G, McDonald JG, Rawls JF (2022) Transcriptional integration of distinct microbial and nutritional signals by the small intestinal epithelium. *Cell Mol Gastroenterol Hepatol* 14:465–493
- Matthijs G, Schollen E, Van Schaftingen E, Cassiman JJ, Jaeken J (1998) Lack of homozygotes for the most frequent disease allele in carbohydrate-deficient glycoprotein syndrome type 1a. *Am J Hum Genet* 62:542–550
- Medus ML, Gomez GE, Zacchi LF, Couto PM, Labriola CA, Labanda MS, Bielsa RC, Clerico EM, Schulz BL, Caramelo JJ (2017) N-glycosylation triggers a dual selection pressure in eukaryotic secretory proteins. *Sci Rep* 7:8788
- Moore BD, Khurana SS, Huh WJ, Mills JC (2016) Hepatocyte nuclear factor 4alpha is required for cell differentiation and homeostasis in the adult mouse gastric epithelium. *Am J Physiol Gastrointest Liver Physiol* 311:G267–G275
- Moravej H, Altassan R, Jaeken J, Enns GM, Ellaway C, Balasubramaniam S, De Lonlay P, Coman D, Mercimek-Andrews S, Witters P, Morava E (2020) Hypoglycemia in Cdg patients due to *Pmm2* mutations: follow up on hyperinsulinemic patients. *Jimd Rep* 51:76–81
- Moreno Macian F, De Mingo Alemany C, Leon Carinena S, Ortega Lopez P, Rausell Felix D, Aparisi Navarro M, Martinez Matilla M, Cardona Gay C, Martinez Castellano F, Albiach Mesado V (2020) Mutations in *Pmm2* gene in four unrelated spanish families with polycystic kidney disease and hyperinsulinemic hypoglycemia. *J Pediatr Endocrinol Metab* 33:1283–1288
- Ouahed J, Spencer E, Kotlarz D, Shouval DS, Kowalik M, Peng K, Field M, Grushkin-Lerner L, Pai SY, Bousvaros A, Cho J, Argmann C, Schadt E, MCGovern DPB, Mokry M, Nieuwenhuis E, Clevers H, Powrie F, Uhlig H, Klein C, Muise A, Dubinsky M, Snapper SB (2020) Very early onset inflammatory bowel disease: a clinical approach with a focus on the role of genetics and underlying immune deficiencies. *Inflamm Bowel Dis* 26:820–842
- Ouyang Y, Zhang W, Huang Y, Wang Y, Shao Q, Wu X, Lu N, Xie C (2021) Effect of helicobacter pylori eradication on hyperplastic gastric polyps: a systematic review and meta-analysis. *Helicobacter* 26:E12838

- Prasher P, Redmond K, Stone H, Bailes J, Nehus E, Preston D, Werthammer J (2020) Persistent hypoglycemia with polycystic kidneys: a rare combination—a case report. *Biomed Hub* 5:32–37
- Qu M, Duffy T, Hirota T, Kay SA (2018) Nuclear receptor Hnf4a transrepresses clock: Bmal1 and modulates tissue-specific circadian networks. *Proc Natl Acad Sci U S A* 115:E12305–E12312
- Schiff M, Roda C, Monin ML, Arion A, Barth M, Bednarek N, Bidet M, Bloch C, Boddaert N, Borgel D, Brassier A, Brice A, Bruneel A, Buissonniere R, Chabrol B, Chevalier MC, Cormier-Daire V, De Barace C, De Maistre E, De Saint-Martin A, Dorison N, Drouin-Garraud V, Dupre T, Echenne B, Edery P, Feillet F, Fontan I, Francannet C, Labarthe F, Gitiaux C, Heron D, Hully M, Lamoureux S, Martin-Coignard D, Mignot C, Morin G, Pascreau T, Pincemaille O, Polak M, Roubertie A, Thauvin-Robinet C, Toutain A, Viot G, Vuillaumier-Barrot S, Seta N, De Lonlay P (2017) Clinical, laboratory and molecular findings and long-term follow-up data in 96 french patients with Pmm2-Cdg (phosphomannomutase 2-congenital disorder of glycosylation) and review of the literature. *J Med Genet* 54:843–851
- Tawiah A, Cornick S, Moreau F, Gorman H, Kumar M, Tiwari S, Chadee K (2018) High Muc2 mucin expression and misfolding induce cellular stress, reactive oxygen production, and apoptosis in goblet cells. *Am J Pathol* 188:1354–1373
- Uhlen M, Fagerberg L, Hallstrom BM, Lindskog C, Oksvold P, Mardinnoglou A, Sivertsson A, Kampf C, Sjostedt E, Asplund A, Olsson I, Edlund K, Lundberg E, Navani S, Szigartyo CA, Odeberg J, Djureinovic D, Takanen JO, Hober S, Alm T, Edqvist PH, Berling H, Tegel H, Mulder J, Rockberg J, Nilsson P, Schwenk JM, Hamsten M, Von Feilitzen K, Forsberg M, Persson L, Johansson F, Zwahlen M, Von Heijne G, Nielsen J, Ponten F (2015) Proteomics. Tissue-based map of the human proteome. *Science* 347:1260419
- Uhlig HH, Powrie F (2018) Translating immunology into therapeutic concepts for inflammatory bowel disease. *Annu Rev Immunol* 36:755–781
- Wang Y, Song W, Wang J, Wang T, Xiong X, Qi Z, Fu W, Yang X, Chen YG (2020) Single-cell transcriptome analysis reveals differential nutrient absorption functions in human intestine. *J Exp Med* 217(2):e20191130
- Yuste-Checa P, Gamez A, Brasil S, Desviat LR, Ugarte M, Perez-Cerda C, Perez B (2015) The effects of Pmm2-Cdg-causing mutations on the folding, activity, and stability of the Pmm2 protein. *Hum Mutat* 36:851–860

Publisher's Note Springer Nature remains neutral with regard to jurisdictional claims in published maps and institutional affiliations.